



PRESENTING CLINICAL SIGNS

DATE History: Pre-I131 evaluation. No murmur.

ECHOCARDIOGRAPHIC FINDINGS

8/17/22 2D, M-mode, and Doppler study.

PERFORMED BY:

Left atrial size is normal. The mitral valve is normal. Left ventricular wall thickness is normal. Left ventricular internal dimensions are normal. Left ventricular systolic function is normal. The aorta and aortic valve are normal. Right atrial and right ventricular dimensions are normal. The tricuspid valve is normal. The pulmonary artery and pulmonic valve appear normal. No heartworms are visualized. No shunting lesions are visualized. No pericardial effusion or cardiac masses are seen.

Dr. Meredith Swart

INTERPRETED BY

Keith Blass, DVM,
MS, DACVIM
(Cardiology)

LA/Ao - 1.28
IVSd - 5.3 mm
LVPWd - 5.0 mm
LVIDd - 15.7 mm
LVIDs - 7.8 mm
FS - 50.3%
LVOT - 1.23 m/s

PATIENT

Tillie Tworek

ASSESSMENT/RECOMMENDATIONS

SPECIES

Normal echocardiogram

Feline

This examination demonstrates no evidence of structural heart disease. As such, no contraindication to I131 therapy is appreciated in the image set.

BREED

No therapy is recommended based on this exam.

DSH

A recheck echocardiogram is recommended if new physical exam and/or clinical abnormalities suggestive of cardiac dysfunction develop.

SEX

Im: 39/121 Se: 1 Lousy compression (JPEG) TWOREK TILLIE Im: 80/125 Se: 1 Lousy compression (JPEG) 1/1/2013 F Swart Veterinary Imaging R SAX PAP 1/1/2013 F Swart Veterinary Imaging

FS

AGE

9 y

WEIGHT

6.6 lb



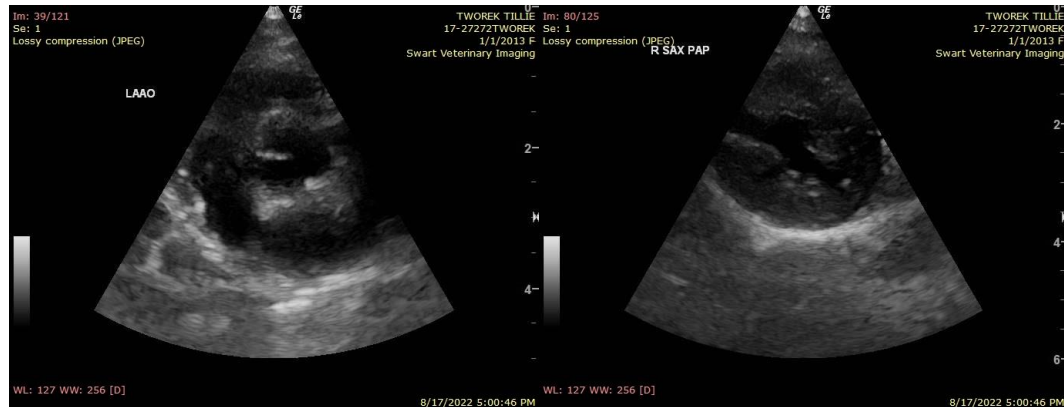

HOSPITAL NAME

The information and recommendations provided are based on the images presented by the referring veterinarian. No evaluation can be communicated regarding pathology that was not visible in the image/video clips provided.

Swart Veterinary
Imaging

Thank you for this referral. If the clinical or image interpretation does not parallel your findings or if I can be of any further assistance please contact me.

REFERRING VET

Keith Blass, DVM, MS, DACVIM (Cardiology)

Dr. Swart



DATE KeithBlass@gmail.com
631-804-5754

8/17/22

PERFORMED BY:

Dr. Meredith Swart

INTERPRETED BY

Keith Blass, DVM,
MS, DACVIM
(Cardiology)

PATIENT

Tillie Tworek

SPECIES

Feline

BREED

DSH

SEX

FS

AGE

9 y

WEIGHT

6.6 lb

HOSPITAL NAME

Swart Veterinary
Imaging

REFERRING VET

Dr. Swart